Erciyes Med J 2020; 42(1): 110-1 • DOI: 10.14744/etd.2019.40327

CASE REPORT - OPEN ACCESS





# Emphysematous Cystitis: A Case Complicated with Bilateral Hydroureteronephrosis

Umran Şumeyse Ertürk<sup>1</sup> , Kadir Yıldırım<sup>2</sup>

**ABSTRACT** 

Emphysematous cystitis is a urinary tract infection with gas formation. Because of life-threatening complications, early diagnosis and treatment of emphysematous cystitis are essential. Many predisposing factors have been described, such as diabetes mellitus and neurogenic bladder. Hydronephrosis without an obstructive lesion has been reported in some emphysematous cystitis cases. In this case report, a 74-year-old female patient was diagnosed with emphysematous cystitis and bilateral hydronephrosis without any predisposing factor. We present the characteristics of the case in this report.

Keywords: Emphysematous cystitis, hydronephrosis, bilateral hydroureteronephrosis

### **INTRODUCTION**

Emphysematous urinary tract infections belonging to the lower or upper urinary tract are associated with gas formation. Cystitis may occur with pyelitis or pyelonephritis (1). Diabetes mellitus and urinary tract obstruction are the most important risk factors. A significant proportion of the patients are women over 60 years of age (2). Abdominal pain, dysuria, pollakiuria, and urgency symptoms might be seen in patients with emphysematous cystitis. The diagnosis is made by imaging of the abdomen by direct radiography or computed tomography (CT) via detecting air in the bladder wall (3). Escherichia coli and Klebsiella pneumoniae are common isolated microorganisms (2). Bacteremia is generally observed in half of the cases. Most cases can be cured by medical treatment and rarely require bladder debridement or partial or total cystectomy (4). In this case, a rare clinical presentation of emphysematous cystitis was observed.

#### **CASE REPORT**

A 74-year-old female was admitted to the emergency department because of fatigue, loss of appetite, and fever. She had no known chronic disease and no history of taking any medication. In the first evaluation, the patient had a high fever (38.2°C) and tachycardia. Blood pressure was 120/70 mmHg. The acute phase reactant levels were high (CRP: 244 mg/L, WBC: 11,300/ mm<sup>3</sup>, and ESR: 68 mm/h), and acute kidney injury was detected (urea: 183 mg/ dL and creatinine: 2.4 mg/dL). The patient was hospitalized in the infectious disease ward. Blood and urine samples were taken for culture tests. Pyuria was detected from the urinalysis. Ceftriaxone treatment was initiated empirically with the clinical diagnosis of sepsis. Grade 1-2 hydroureteronephrosis and trabecular bladder wall appearance were detected in urinary system ultrasonography. Abdominal CT was performed for detecting urinary stones without intravenous contrast. CT showed decrease in the size of the kidneys (right kidney: 8.5×6 cm, left kidney: 7×4 cm), grade 3 right hydroureteronephrosis, and grade 2 left hydroureteronephrosis. No stone was observed in the bilateral urinary tract. Air-fluid appearance was observed in the bladder lumen, and the air bubbles were also detected in the submucosal area in the bladder. The bladder wall was diffusely thickened. Radiological findings supported emphysematous cystitis (Fig. 1 and 2). Urinary catheter was inserted based on CT findings. There were no risk factors for immunosuppression (blood glucose level: 98 mg/dL, HbA1c: 5.6%, Anti-HIV: Negative). E. coli was isolated from blood and urine cultures. The isolate was susceptible to common antibiotics used for urinary system infections (Becton, Dickinson and Company 7 Loveton Circle Sparks, Maryland 21152, USA). The patient recovered gradually; acute phase laboratory test findings indicated return to normal values. Renal dysfunction also improved. Antibiotic regimen of 14 days was completed. Upon full recovery, the patient was discharged from the hospital.

#### **DISCUSSION**

Emphysematous urinary tract infections are life-threatening diseases. Delay in diagnosis may resulted in sepsis and bladder rupture in patients (5). Rectovesical, colovesical, and enterovesical fistula should be considered in the dif-

Cite this article as: Ertürk UŞ, Yıldırım K. Emphysematous Cystitis: A Case Complicated with Bilateral Hydroureteronephrosis. Erciyes Med J 2020; 42(1): 110-1.

<sup>1</sup>Department of Infectious Disease, King Hamad University Hospital, Bahrain <sup>2</sup>Department of Urology, Elaziğ Fethi Sekin City Hospital, Elaziğ, Turkey

Submitted 26.11.2019

**Accepted** 06.12.2019

Available Online Date 14.01.2020

## Correspondence

Umran Sumeyse Ertürk,
Department of Infectious
Disease, King Hamad
University Hospital, Bahrain
Phone: +973 3220 9581
e-mail:
drumran\_08@hotmail.com

©Copyright 2020 by Erciyes University Faculty of Medicine -Available online at www.erciyesmedj.com

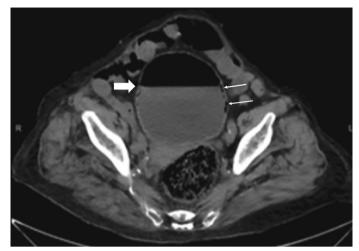

Figure 1. Computed tomography image showing distension of the urinary bladder with diffuse intramural gas (thin arrows) and intraluminal gas-fluid level (thick arrow)

ferential diagnosis if an air image is detected in the bladder lumen. As therapy, supportive treatment with intravenous parenteral antibiotic might be sufficient in most of the cases like in the presented case. Bladder irrigation may also be required in some cases (6).

Diabetes mellitus and neurogenic bladder have been described as the main risk factors for emphysematous cystitis. Although some of the patients with emphysematous cystitis did not have stenosis or hydronephrosis, these complications were observed in our patient (7). In the literature, hydronephrosis with emphysematous cystitis has been reported in one patient who was receiving chemotherapy for malignancy (8). Our patient did not have diabetes mellitus or any other immunocompetent, which is a rare situation. For this reason, physicians should consider the possibility of emphysematous cystitis in immunocompetent patients as well.

In conclusion, emphysematous cystitis and hydronephrosis can be seen in immunocompetent patients and may be treated with antibiotic and supportive therapy. The early diagnosis is life-saving. The revealing of gas shadow in the urinary bladder wall might be a clue of emphysematous cystitis, and the patients should be evaluated as soon as possible and appropriate therapy should be initiated promptly. It should be kept in mind that invasive procedures may be required in some cases.

**Informed Consent:** Written informed consent was obtained from patients who participated in this study.

Peer-review: Externally peer-reviewed.

**Author Contributions:** Concept – UŞE, KY; Design – UŞE, KY; Supervision – UŞE, KY; Materials – UŞE, KY; Data Collection and/or Processing – UŞE, KY; Analysis and/or Interpretation – UŞE, KY; Literature Search – UŞE, KY; Writing – UŞE, KY; Critical Reviews – UŞE, KY.

Conflict of Interest: There is no conflict of interest in this study.

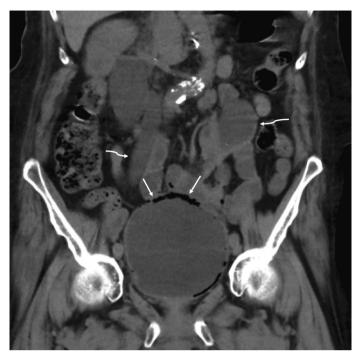

Figure 2. Computed tomography image showing diffuse intramural gas (thin arrows) and bilateral hydroureteronephrosis (curved arrows)

**Financial Disclosure:** The authors declared that this study has received no financial support.

#### **REFERENCES**

- Syed S, Alrifai T. Concurrent emphysematous pyelonephritis (EPN) and emphysematous cystitis (EC) presenting with septic shock. BMJ Case Rep 2019; 12(6). pii: e229154. [CrossRef]
- Li S, Wang J, Hu J, He L, Wang C. Emphysematous pyelonephritis and cystitis: A case report and literature review. J Int Med Res 2018; 46(7): 2954–60. [CrossRef]
- Dekeyzer S, Houthoofd B. Emphysematous Cystitis. J Belg Soc Radiol 2018; 102(1): 66. [CrossRef]
- Kildegaard S, Jensen JB. Emphysematous cystitis leading to bladder necrosis and acute cystectomy - report of a rare case with fatal outcome. Scand J Urol 2019; 21: 1–2. [CrossRef]
- Hudnall MT, Jordan BJ, Horowitz J, Kielb S. A case of emphysematous cystitis and bladder rupture. Urol Case Rep 2019; 24: 100860.
- Weintrob AC, Sexton DJ. Emphysematous urinary tract infections. Available from: URL: https://www.uptodate.com/contents/emphysematous-urinary-tract-infections?search=Emphysematous%20 urinary%20tract%20infections.%20In%20J.%20Mitty%20(Ed.), &source=search\_result&selectedTitle=1~150&usage\_type=default&display\_rank=1. Accessed January 14, 2020.
- Abusnina W, Shehata M, Nassri S, Zeid F. Emphysematous cystitis. Cleve Clin J Med 2019; 86(1): 10–1. [CrossRef]
- Ma JF, McClenathan JH. Emphysematous cystitis. J Am Coll Surg 2001; 193(5): 574. [CrossRef]