

Bleeding Polyp of the Nasal Septum

Satvinder Singh Bakshi 回

An 18-year-old male presented with recurrent bleeding episodes from his right nostril since 2 months. He had a history of continuous nose picking since 1 year but no history of headache or nasal obstruction. On examination, a reddish mass was observed developing from the right nasal septum (Fig. 1). A provisional diagnosis of the bleeding polyp of the nasal septum was performed, and the mass was excised along with its cauterized base. Postoperative biopsy confirmed capillary hemangioma (Fig. 2). The patient was asymptomatic at 3-month follow-up with no evidence of recurrence.

Histopathologically, hemangioma can be divided into capillary, cavernous, and mixed types. Among these, capillary hemangioma is the most frequent type, is observed mostly in vounger population and in the anterior septal cartilage. and can regress spontaneously. Cavernous hemangioma is rare, observed in late adulthood and in the bony nasal septum or lateral nasal wall. Bleeding polyp of the nasal septum is a type of capillary hemangioma. Its incidence is higher in females than in males, and it is common in the third decade of life (1). Gingiva is the most common site, but its occurrence in the nasal cavity is unusual. Various proposed etiologies include trauma, hormonal imbalance, and arteriovenous malformation (2). Patients usually present with symptoms such as unilateral epistaxis, nasal obstruction, nasal discharge, and headache depending on the site of lesion (1). Its diagnosis is clinical although contrast-enhanced CT may be necessary for an extensive lesion. The standard treatment is excision, which can be performed using various techniques such as cold instrumentation, electrocoagulation, cryotherapy, and LASER. Further, recurrences are rare and long-term follow-up is not required (2).

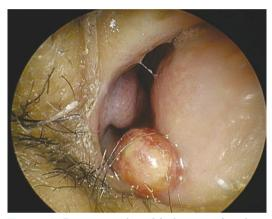

Figure 1. Patient with reddish mass developing from the right side of the nasal septum

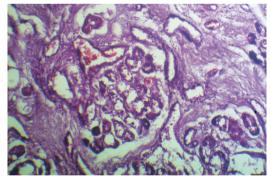

Figure 2. Multiple congested and dilated blood vessels separated by fibrous septae and collagen bundles [H&E, 40×]

Informed Consent: Written informed consent was obtained from patient who participated in this study.

Peer-review: Externally peer-reviewed.

Conflict of Interest: The author have no conflict of interest to declare.

Financial Disclosure: The author declared that this study has received no financial support.

REFERENCES

- 1. Baki A. Nasal Septal Cavernous Hemangioma. J Craniofac Surg 2018;29(2):e135-e6.
- Chi TH, Yuan CH, Chien ST. Lobular capillary hemangioma of the nasal cavity: a retrospective study of 15 cases in taiwan. Balkan Med J. 2014 Mar;31(1):69–71. [CrossRef]

Cite this article as: Bakshi SS. Bleeding Polyp of the Nasal Septum. Erciyes Med J 2019; 41(4): 459

Department of ENT and Head and Neck Surgery, All India Institute of Medical Sciences Mangalagiri, ENT Guntur Andhra Pradesh, India

Submitted 27.06.2019

Accepted 06.08.2019

Available Online Date 29.10.2019

Correspondence Satvinder Singh Bakshi, House 1A, Selvam apartments, 71 Krishna Nagar Main Road, Krishna Nagar Pondicherry 605008, India Phone: +9698420998 e.mail: saty.bakshi@gmail.com

©Copyright 2019 by Erciyes University Faculty of Medicine -Available online at www.erciyesmedj.com

